

i-CAT Cone Beam Volumetric Tomography Scan

Imaging Sciences International Inc.
1910 North Penn Road
Hatfield, PA 19440
Tel: (215) 997-5666

Patient: Sample Lateral TMJ Report
DOB: 02/03/1965
Referred by:
Study Date: 08/25/2004

Right

Left

SMV View



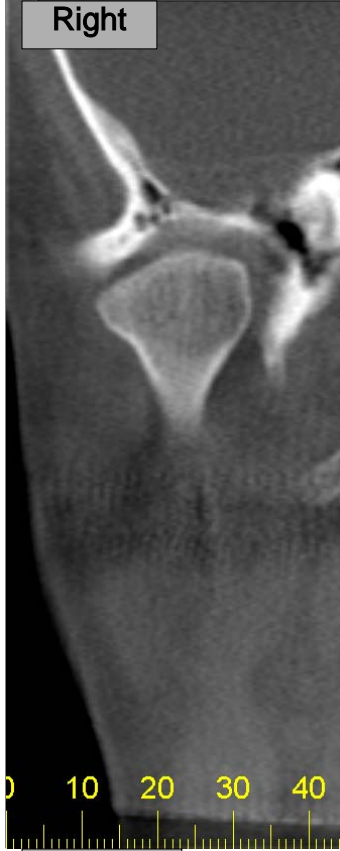

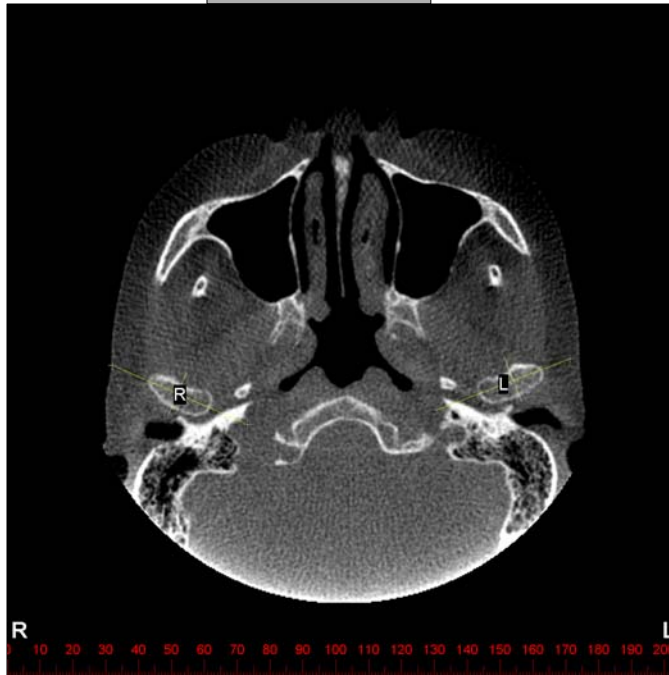

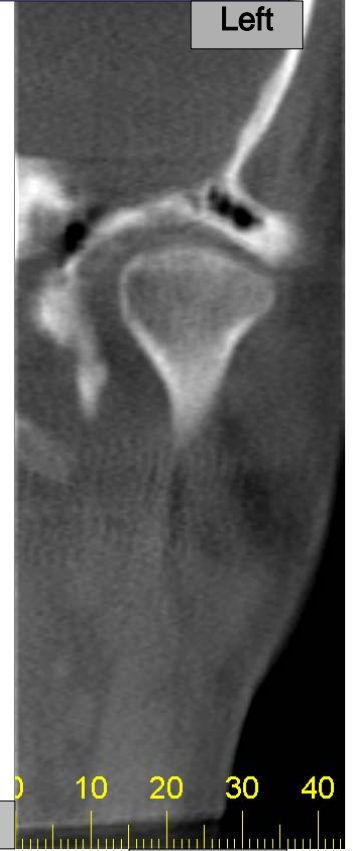

All lateral & frontal images are actual size (1:1)

Right Lateral

Left Lateral

